Neonatal haemochromatosis (NH) Condition for which Ig has an established therapeutic role.

Pregnant woman with previous fetal lossNeonate with haemochromatosis
 Pregnant women who have had a previous pregnancy affected by neonatal haemochromatosis Neonate with neonatal haemochromatosis
Evidence of probable benefit – more research needed (Category 2a)
Neonatal haemochromatosis (NH) manifests in the fetus and newborn, and is characterised by abnormal accumulation of iron in the liver and extra-hepatic tissues. Affected neonates present with fulminant liver failure, usually in the context of a history of prematurity, intrauterine growth retardation and oligohydramnios. NH differs from most other causes of neonatal liver disease, other than congenital infections, in that the condition begins in utero and fulminant liver disease is manifested in the first few days of life. The aetiology and pathogenesis remains uncertain. The NH phenotype may be the outcome of numerous disease processes. There is also evidence, however, that NH is an alloimmune disorder. First, there is an approximate 80 percent likelihood of NH once a woman has an affected baby. Second, mothers can have affected babies with different fathers. It has not been described that fathers can have affected half-siblings with different mothers. Symptoms and signs Affected neonates present with signs of liver failure, including extreme cholestasis, hypoalbuminaemia, coagulopathy, ascites and hypoglycaemia. Diagnosis of neonatal haemochromatosis is made after other causes of neonatal liver failure have been ruled out. In addition to extensive iron deposition (siderosis), liver biopsy would show cirrhosis with diffuse fibrosis, bile duct proliferation, and giant cells. Siderosis is also present in other tissues and viscera (e.g. epithelial tissues and the heart), but not in reticuloendothelial cells. Occurrence NH is a rare disease but the rate of recurrence after the index case in a sibship is up to 80 percent. Prognosis About 20 percent survival with medical treatment.
A trial compared the impact of intravenous immunoglobulin (IVIg) on pregnancy outcome of women whose most recent pregnancy had resulted in neonatal haemochromatosis (NH) with historical controls (randomly selected previously affected pregnancies). All 15 pregnancies resulted in live births. NH was diagnosed in 11, but responded to medical treatment. By contrast, there were two successful outcomes in controls (Biotext 2004). (Rand et al 2009) describes successful treatment of NH in neonates using exchange transfusion and IVIg.

Diagnosis Requirements A diagnosis must be made by any medical officer.

Qualifying Criteria for Ig Therapy	Pregnant women who have had a previous pregnancy affected by neonatal haemochromatosis
	 Pregnant woman with a previous pregnancy ending in delivery of a fetus shown to have had NH
	Neonate with neonatal haemochromatosis
	 A diagnosis of neonatal haemochromatosis confirmed in a neonate by findings of high iron on biopsy OR A diagnosis of neonatal haemochromatosis confirmed in a neonate by
	MRI demonstration of iron overload
Review Criteria for Assessing	
the Effectiveness of Ig Use	Pregnant women who have had a previous pregnancy affected by neonatal haemochromatosis
	Review is not mandated for this indication however the following criteria may be useful in assessing the effectiveness of therapy.
	Pregnancy outcomes
	OR
	Neonatal outcomes
	Neonate with neonatal haemochromatosis
	Review is not mandated for this indication however the following criteria may be useful in assessing the effectiveness of therapy.
	Neonatal outcomes

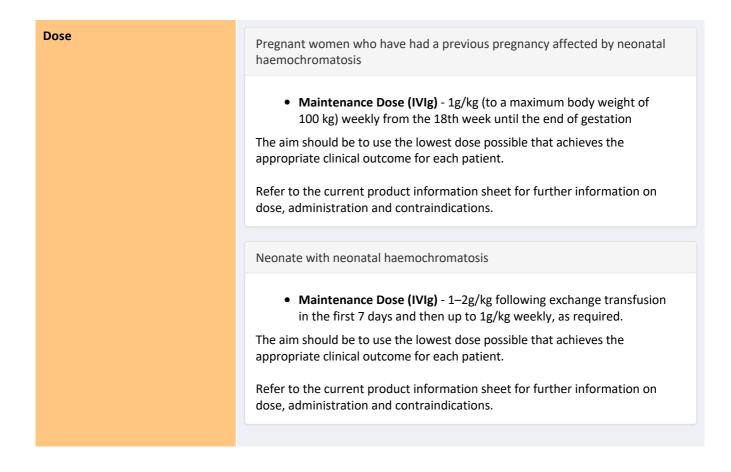

Bibliography

Biotext 2004, 'Summary data on conditions and papers', in *A systematic literature review and report on the efficacy of intravenous immunoglobulin therapy and its risks*, commissioned by the National Blood Authority on behalf of all Australian Governments. Available from:

https://www.blood.gov.au/system/files/A-systematic-literature-review-and-report-on-the-efficacy-of-IVIg-therapy-andits-risks.pdf

Flynn, DM, Mohan, N, McKiernan, P, et al 2003, 'Progress in treatment and outcome for children with neonatal haemochromatosis', *Archives of Disease in Childhood – Foetal Neonatal Edition*, vol. 88, no. 2, pp. F124–7.

Knisely, AS, Mieli-Vergani, G & Whitington, PF 2003, 'Neonatal haemochromatosis', *Gastroenterology Clinics of North America*, vol. 32, no. 3, pp. 877–89, vi–vii.

Rand, EB, Karpen, SJ, Kelly, S, et al 2009, 'Treatment of hemochromatosis with exchange transfusion and intravenous immunoglobulin', *Journal of Pediatrics*, vol. 155, no. 4, pp. 566–71.

Rodriguez, F, Kallas, M, Nash, R, et al 2005, 'Neonatal haemochromatosis – medical treatment vs. transplantation: the King's experience', *Liver Transplantation*, vol. 11, no. 11, pp. 1417–24.

Schneider, BL 1996, 'Neonatal liver failure', Current Opinion in Paediatrics, vol. 8, pp. 495–501.

Whittington, PF & Hibbard, JU 2004, 'High-dose immunoglobulin during pregnancy for recurrent neonatal haemochromatosis', *Lancet*, vol. 364, pp. 1690–8.

Whittington, PF, Kelly, S & Ekong, UD 2005, 'Neonatal haemochromatosis: foetal liver disease leading to liver failure in the foetus and newborn', *Paediatric Transplantation*, vol. 9, pp. 640–5.

Generated on: 20 March 2020